 \Box _____10µ___10µ___10µ___10µ___10µ____10µ___10µ___10µ___10µ___10µ____10µ____10µ___

VIP[[[

*0000

Image



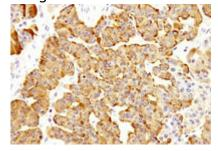

$\square\square\square\square\square\square\square\square$ *

Image



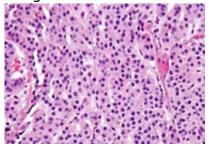

HE

Image



	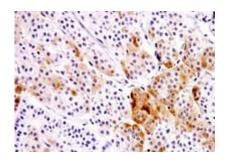 000000	000000000
	• 000000000043%0000023%0	00000000000000000000000000000000000000
□□□□□□□ □Zollinger-Ellison □□□□□ ^{1,2} □	 26_98 00_0056_0 0171_93_0 173_0 08_75_0 	00000000000000000000000000000000000000
	 	
VIPDDD DWDHADDDD1,20	 89_100 067_100 044_100 014_33 	
	 58_100%_ 045_96%_ 318%_ 0000000000000000 000000000014_41%_ 	0000000000000

NIPHS: non-insulinoma pancreatogenous hypoglycemia syndrome, WDHA: watery diarrhea hypokalemia achlorhydria

1□Ito T, Jensen R. Expert Opin Pharmacother. 2021; 22: 685-693.

200000000.000.2014; 111: 2263-2271.

3 Khan MS, et al. World J Gastroenterol. 2020; 26: 4537-4556.

0000 0. 0000000000NET00000000000, 00000, 00, 2011

NENDODDDDDDDDDDDDDDDDDDDDDDDDDDDDDDDDDD
NEN
□□□□

 $\textbf{Source URL:} \ \textit{https://www.loadtest.pro.novartis.com/products/lutathera/diagnosis/04$